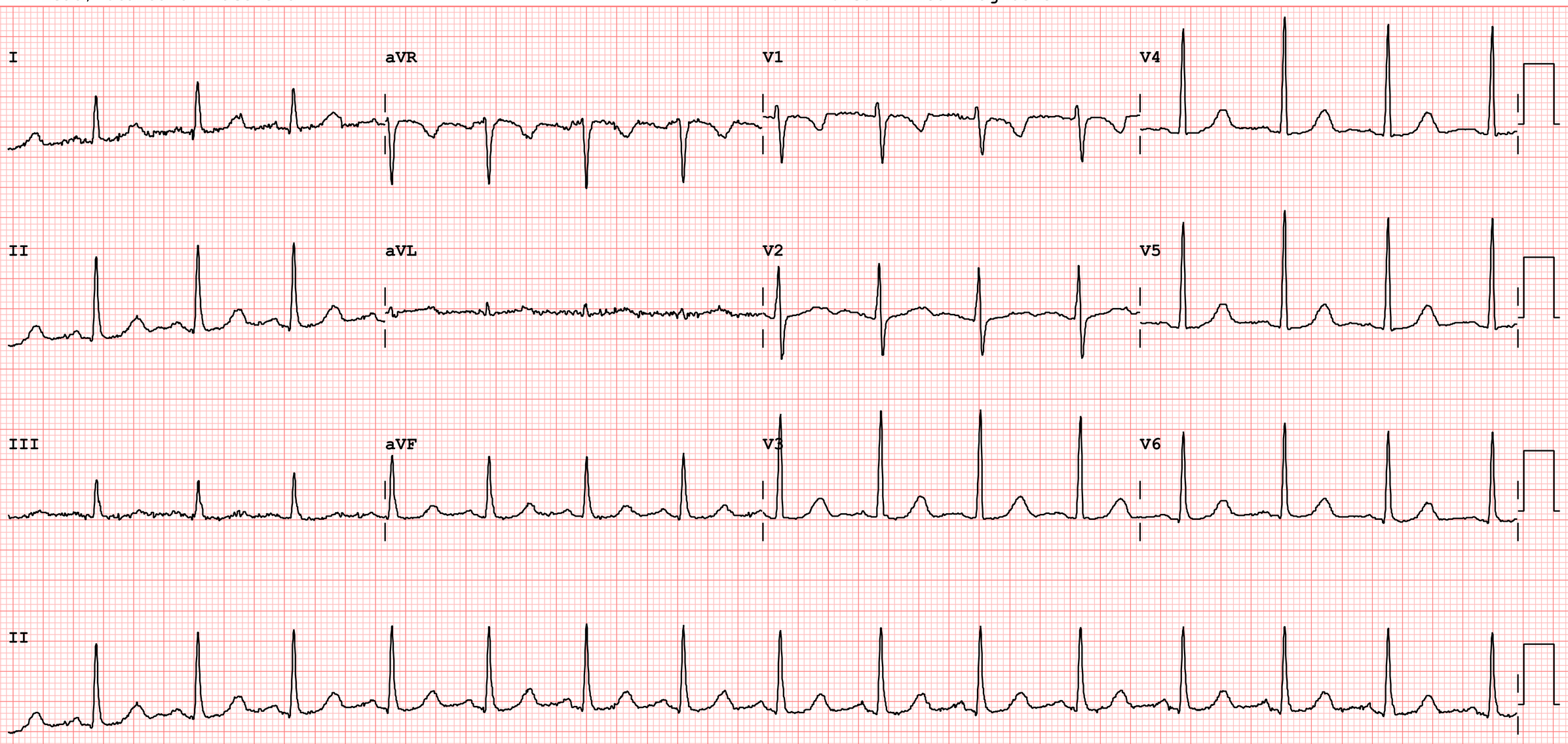
BURRI RAMADEVI 13/08/2021 12:20:03

61 Years Female SRINIVASA HEART CENTRE,HNK,WGL.

Rate	91	. SINUS RHYTHM.....normal P axis, V-rate 50- 99	
RR	659	. ABNORMAL R-WAVE PROGRESSION, EARLY TRANSITION.....QRS area>0 in V2	
PR	152		
QRSD	91		
QT	390		
QTcB	480		
QTcF	448		
--AXIS--			
P	63		
QRS	59	- OTHERWISE NORMAL ECG -	
T	39		

12 Lead; Standard Placement Unconfirmed Diagnosis



Device: Speed: 25 mm/sec Limb: 10 mm/mV Chest: 10.0 mm/mV F 60~ 0.15-150 Hz 100B CL P?